



The Stone Clinic
3727 Buchanan Street, San Francisco, CA 94123
(P) 415.563.3110 (F) 415.563.3301

MRI for Knee – 6 Scans

Axial T₂



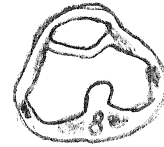

Sagittal T₁
Sagittal T₂
Sagittal STIR



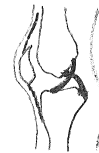

Coronal T₁
Coronal STIR



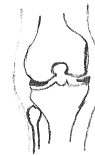

X-RAY for Knee – 4 Views

AP Weight-bearing (14 x 51) Long Film
Capture hip socket and ankle if possible



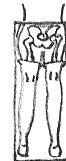

PA Weight-bearing (14 x 17)
Knees flexed minimum 45°, prefer 60°



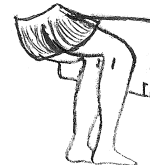

Merchant View (7 x 17)



Lateral Weight-bearing
Condyles superimposed



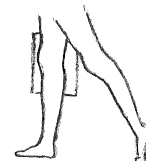

For questions on this imaging protocol please contact Mark Coleman, R.T. at The Stone Clinic